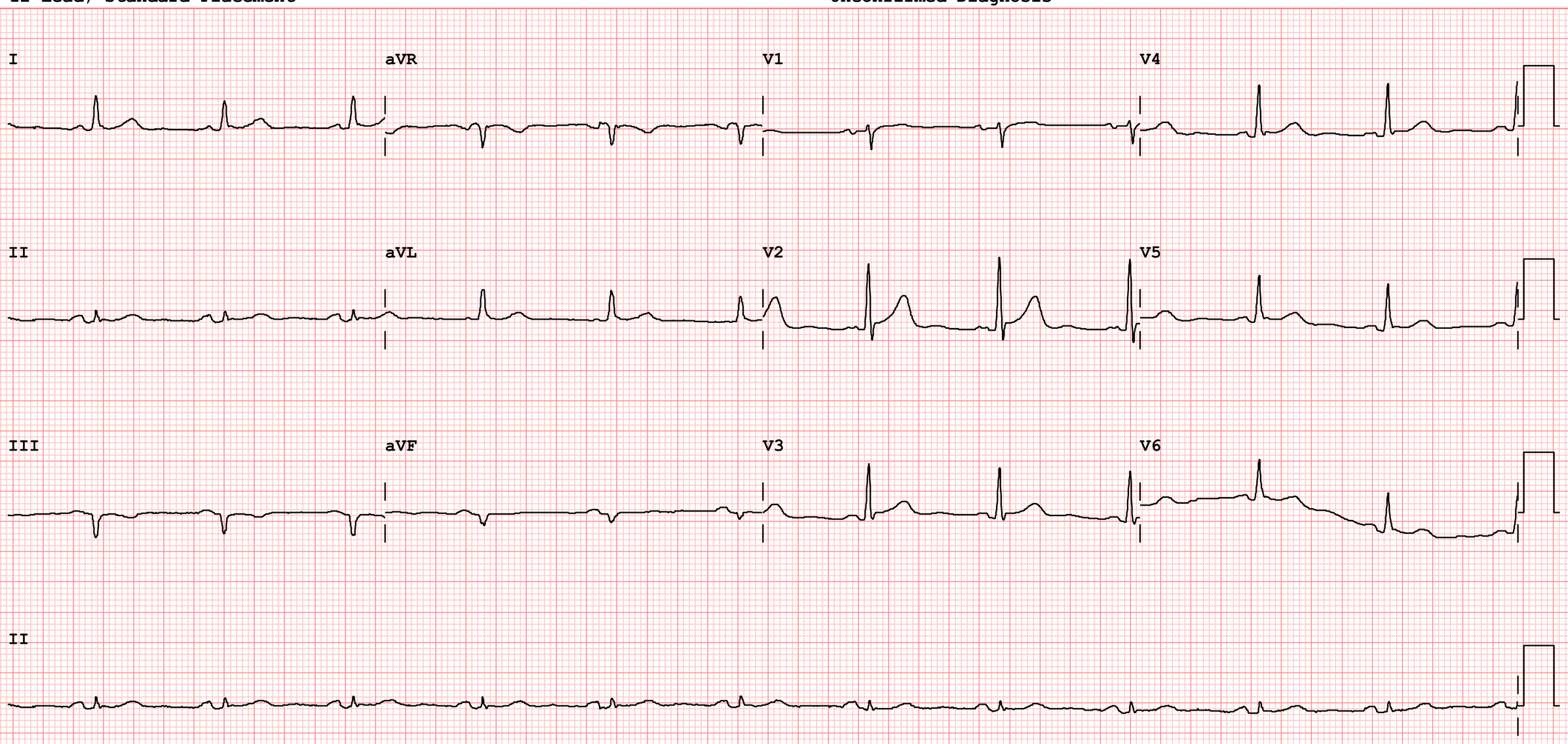
N JAYANTHKUMAR 01/02/2024 12:06:49

74 Years Male SRINIVASA HEART CENTRE,HNK,WGL.

Rate	70	. SINUS RHYTHM.....normal P axis, V-rate 50- 99
RR	857	. ABNORMAL R-WAVE PROGRESSION, EARLY TRANSITION.....QRS area>0 in V2
PR	139	. INFERIOR INFARCT, OLD.....Q >35mS, II III aVF
QRSD	81	. LATERAL LEADS ARE ALSO INVOLVED.....lat Q or ST-T abnormalities
QT	356	. BASELINE WANDER IN LEAD(S) V6
QTcB	385	
QTcF	375	
--AXIS--		
P	60	
QRS	-17	
T	7	

- ABNORMAL ECG -

12 Lead; Standard Placement Unconfirmed Diagnosis



Device: Speed: 25 mm/sec Limb: 10 mm/mV Chest: 10.0 mm/mV F 60~ 0.15-150 Hz 100B CL P?